

## SPECIAL REPORT



# Consensus Statement on the Management of Nonthrombotic Iliac Vein Lesions From the VIVA Foundation, the American Venous Forum, and the American Vein and Lymphatic Society

Kush R. Desai<sup>1</sup>, MD; Saher S. Sabri<sup>1</sup>, MD; Steve Elias, MD; Paul J. Gagne, MD; Mark J. Garcia, MD; Kathleen Gibson<sup>1</sup>, MD; Misaki M. Kiguchi<sup>1</sup>, MD; Santhosh J. Mathews<sup>1</sup>, MD; Erin H. Murphy<sup>1</sup>, MD; Eric A. Secemsky<sup>1</sup>, MD; Windsor Ting<sup>1</sup>, MD; Raghu Kolluri<sup>1</sup>, MD

**ABSTRACT:** A nonthrombotic iliac vein lesion is defined as the extrinsic compression of the iliac vein. Symptoms of lower extremity chronic venous insufficiency or pelvic venous disease can develop secondary to nonthrombotic iliac vein lesion. Anatomic compression has been observed in both symptomatic and asymptomatic patients. Causative factors that lead to symptomatic manifestations remain unclear. To provide guidance for providers treating patients with nonthrombotic iliac vein lesion, the VIVA Foundation convened a multidisciplinary group of leaders in venous disease management with representatives from the American Venous Forum and the American Vein and Lymphatic Society. Consensus statements regarding nonthrombotic iliac vein lesions were drafted by the participants to address patient selection, imaging for diagnosis, technical considerations for stent placement, postprocedure management, and future research/educational needs.

**Key Words:** disease management ■ iliac vein ■ lower extremity ■ stents ■ venous insufficiency

**A** nonthrombotic iliac vein lesion (NIVL) is defined by extrinsic compression of the iliac vein, most typically occurring between arterial structures and the vertebral body of the spine. This compression results in intrinsic venous luminal stenosis (Figure 1A), characterized by vessel wall fibrosis and intraluminal webs or spurs.<sup>1,2</sup> Although comprehensive population-based prevalence studies are lacking, smaller computed tomography (CT)-based investigations have reported anatomic compression in up to 70% of the asymptomatic population.<sup>3,4</sup> Symptoms of lower extremity chronic venous insufficiency or pelvic venous disease can develop secondary to NIVL. Factors that determine symptomatic manifestations of anatomic compression remain unclear. Symptoms may present along a spectrum, including asymmetrical edema, pain (manifested when walking or standing for

extended periods of time), secondary varicose veins, and venous ulcerations.<sup>5</sup> Prevalence estimates from single-center studies suggest that NIVL occurs in 53% to 87% of patients with Clinical-Etiology-Anatomy-Pathophysiology class 4 to 6 venous disease.<sup>6,7</sup> Thus, patient selection based on symptoms is a key factor, given that anatomic compression has been observed in both symptomatic and asymptomatic patients.

Venous duplex ultrasound, insufficiency (reflux) examinations, and axial imaging are most commonly used to assess for the presence of a NIVL. Venography and intravascular ultrasound (IVUS) are the mainstays for endovascular assessment of NIVL and planning before stent placement.<sup>8</sup> IVUS has become the primary modality by which NIVLs are evaluated and an important tool for the evaluation of lesion severity, as well as an adjunct

Correspondence to: Saher S. Sabri, MD, Division of Vascular and Interventional Radiology, Department of Radiology, MedStar Georgetown University Hospital, 3800 Reservoir Rd NW, Washington, DC 20016. Email saher.s.sabri@medstar.net

For Sources of Funding and Disclosures, see page XXX.

© 2024 The Authors. *Circulation: Cardiovascular Interventions* is published on behalf of the American Heart Association, Inc., by Wolters Kluwer Health, Inc. This is an open access article under the terms of the [Creative Commons Attribution Non-Commercial-NoDerivs](https://creativecommons.org/licenses/by-nc-nd/4.0/) License, which permits use, distribution, and reproduction in any medium, provided that the original work is properly cited, the use is noncommercial, and no modifications or adaptations are made.

*Circulation: Cardiovascular Interventions* is available at [www.ahajournals.org/journal/circinterventions](http://www.ahajournals.org/journal/circinterventions)



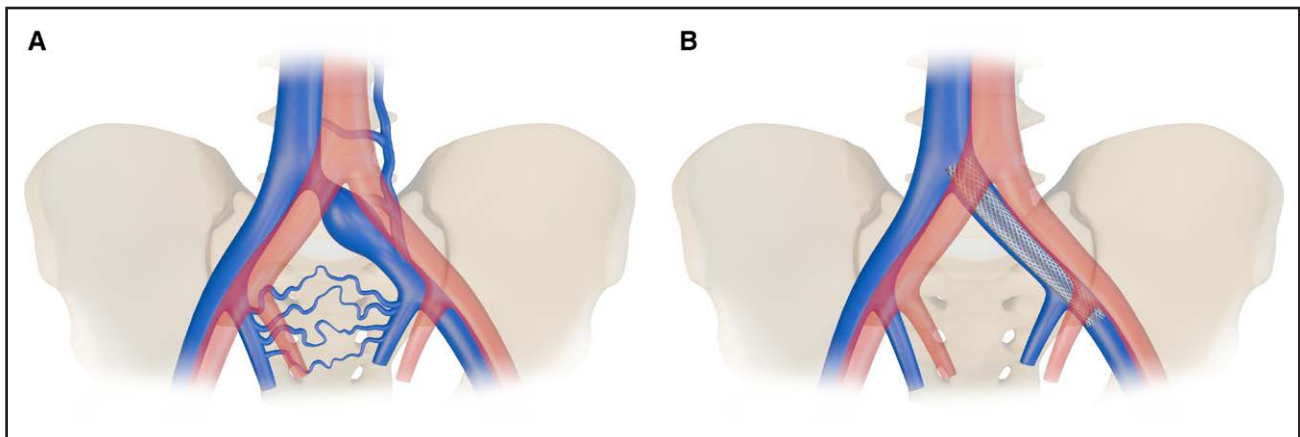

**Figure 1. Schematic rendering of nonthrombotic iliac vein lesion causes.**

**A**, Compression of the left common iliac vein by the left common iliac artery with collateral formation; and **B**, poststent placement.

to endovascular intervention.<sup>9</sup> In appropriately selected patients with moderate or severe symptoms, stent placement (Figure 1B) can result in improved pain, swelling, quality of life (QOL), and, when present, the healing of venous stasis ulcers.<sup>5</sup> Stent patency is well preserved in the majority of cases, with a low incidence of clinically driven need for reintervention.<sup>10</sup> However, inappropriate stent placement or inappropriate stent sizing can result in undesired outcomes, such as a lack of symptom improvement or stent migration.

To provide guidance for providers treating patients with NIVL, the VIVA Foundation convened a multidisciplinary group of leaders in venous disease management with representatives from the American Venous Forum and the American Vein and Lymphatic Society. The consensus statements published here were drafted by the participants and reflect the agreement of at least 80% of participants regarding patient selection for treatment, imaging considerations for diagnosis, technical considerations for stent placement, optimal postprocedure medical therapy and surveillance, and future directions in research and education.

## PATIENT SELECTION FOR NIVL STENT PLACEMENT

Consensus recommendations:

1. Stent placement for NIVL may be appropriate in the presence of asymmetrical edema significantly affecting QOL, after excluding other systemic causes of edema and primary lymphedema.
2. Stent placement for NIVL may be appropriate in the presence of progressive Clinical-Etiology-Anatomy-Pathophysiology class 4 to 6 venous disease or venous claudication with minimal superficial venous disease or following previous treatment of underlying superficial venous reflux.
3. Stent placement for NIVL is inappropriate in patients with minimal to no symptoms.

4. Prophylactic stent placement for NIVL is inappropriate in asymptomatic patients to prevent possible future venous thromboembolism events.
5. Stent placement for NIVL may have a role in some cases with QOL-impacting chronic pelvic pain (CPP) of venous origin in the presence of dilated parauterine veins with or without pelvic venous reflux.

NIVL typically leads to asymmetrical swelling and seldom presents with symmetrical bilateral edema. Rarely, asymptomatic compression may be present bilaterally and at the iliac confluence.<sup>5</sup> Bilateral edema, when encountered, is generally attributable to factors such as medications (ie, calcium channel blockers), lymphedema, bilateral superficial venous reflux, or other systemic causes (Table).<sup>11–13</sup> Before intervening on a NIVL, it is critical to evaluate and exclude other potential causes of bilateral edema. Significant edema extending to the thigh that affects QOL may warrant intervention, whereas limited ankle edema may not warrant intervention, and other potential etiologies should be investigated.

The treatment of NIVL has primarily relied on data derived from single-center cohort studies and investigational device exemption studies. Studies evaluating iliac vein stent placement in investigational device exemption trials have demonstrated sustained improvements in outcomes, including Venous Clinical Severity Score and QOL, for the NIVL population that are comparable to those observed in the postthrombotic syndrome population.<sup>14</sup> However, there is significant heterogeneity among studies, including inclusion/exclusion criteria and outcomes reporting/assessment. These inherent limitations serve as a cautionary reminder against relying exclusively on these trials for guiding patient selection.

Indirect evidence suggests the potential benefits of stent placement for NIVL in patients with venous ulcers. A 2020 meta-analysis, encompassing both retrospective and prospective studies, compared standard medical therapy (a variable combination of compression therapy

**Table. Other Causes of Lower Extremity Edema<sup>11</sup>**

Primary cause	Mechanism of action	Unilateral	Bilateral
Cardiac: right heart failure	Increased central venous hypertension leading to increased capillary permeability and an increase in plasma volume		X
Biventricular failure			X
Heart failure with preserved ejection fraction			X
Hepatic	Decreased protein synthesis and decreased plasma oncotic pressure leading to increased systemic venous hypertension and capillary permeability		X
Renal	Increased protein loss leading to decreased plasma oncotic pressure and increased plasma volume through sodium/water retention		X
Thyroid and adrenal disorders	Abnormal water excretion and hyponatremia		X
Obstructive sleep apnea	Increase in pulmonary vascular resistance, pulmonary hypertension, and resultant capillary hydrostatic pressure		X
Allergic cause: angioedema and urticaria	Increased capillary permeability		X
Malabsorption and malnutrition	Decreased protein synthesis and decreased plasma oncotic pressure		X
Pregnancy related	Increased plasma volume		X
Premenstrual edema	Increased plasma volume		X
Idiopathic	Unknown		X
Drugs: calcium channel blockers, vasodilators, NSAIDs, antiepileptics, antidepressants, antipsychotics, hormone therapy, corticosteroids, alpha adrenergic blockers, chemotherapy, thiazolidinediones	Various mechanisms including increased capillary permeability from vasodilation, increased plasma volume by sodium/water retention, and increased capillary permeability		X
Lipedema	Adipose tissue accumulation		X
Lymphedema*	Excessive accumulation of lymphatic fluid. This chronic and advancing buildup of protein-rich fluid in the interstitial and fibro-adipose tissues surpasses the lymphatic system's ability to effectively transport this fluid	X	X
Chronic venous insufficiency*	Increased venous hypertension and capillary permeability	X	X
IVC or iliac vein obstruction/deep vein thrombosis/superficial vein thrombosis*	Increased venous hypertension and capillary permeability	X	X
Cellulitis*	Increase capillary permeability	X	X
Complex regional syndrome*	Increased capillary permeability is mediated by neurogenic/proinflammatory cytokines	X	X
Tumor/mass/radiation therapy*	Increase local venous hypertension	X	X
Veno-venous or lympho-venous malformations	Increased venous hypertension and capillary permeability		X
Compartment syndrome	Local venous hypertension resulting in increased capillary permeability		X
Ruptured baker's cyst	Extravascular fluid accumulation and increased capillary permeability		X
Ruptured calf muscle/intramuscular hematoma	Extravasation of blood and inflammation-related increased capillary permeability		X

IVC indicates inferior vena cava; and NSAIDs, nonsteroidal anti-inflammatory drugs.

\*These conditions can present as unilateral or bilateral edema based on the underlying pathology.

and anticoagulation) to endovascular revascularization with stent placement for iliac vein obstruction.<sup>15</sup> This analysis revealed a 62% ulcer healing rate (mean healing time: 3 months) and a 10% recurrence rate for standard medical therapy. In contrast, stent placement exhibited a higher healing rate of 76% (mean healing time: 2.2 months) and a lower medical therapy recurrence rate of 2%. It should be noted, however, that this cohort included both NIVL and thrombotic etiologies. Stent placement for NIVL may be of value in patients presenting with C4-6 disease, specifically in patients

experiencing lifestyle-limiting venous stasis symptoms where there is minimal superficial venous reflux or persistent symptoms despite prior treatment for superficial venous reflux.

NIVL has been associated with symptoms beyond lower extremity venous stasis. A single retrospective study demonstrated the presence of NIVL in a significant number of patients who had cryptogenic strokes due to a patent foramen ovale.<sup>16</sup> However, the optimal management of this association is uncertain. More commonly, CPP has been associated with NIVL. CPP

impacts up to 26% of women worldwide at some point during their lives. The cause of CPP may be a nongynecologic pathogenesis in up to 80% of patients,<sup>17</sup> and venous causes (formerly termed pelvic congestion syndrome) may account for nearly a third of cases.<sup>18</sup> CPP from pelvic venous disease can be caused by reflux (gonadal or internal iliac vein), compression (left renal vein or left common iliac vein), or a combination of reflux and obstruction.<sup>19,20</sup> The specific role of NIVL, when present, is of growing clinical interest, where it is postulated that it may result in increased pressure in the pelvic reservoir as a primary or secondary cause of CPP.<sup>21,22</sup> A single-center retrospective review of 271 women presenting with CPP and pelvic venous disease found that patients with a combination of gonadal vein reflux and NIVL experienced improved symptom relief with either simultaneous or staged iliac vein stent placement and ovarian vein embolization relative to ovarian vein embolization alone.<sup>23</sup> Smaller single-center series have likewise shown improvement in CPP with NIVL treatment.<sup>21,24</sup> However, the indeterminate causative role of reflux and obstruction, when both are present, has not been fully characterized and requires further study to determine optimal treatment strategies.

## IMAGING CONSIDERATIONS FOR NIVL DIAGNOSIS

Consensus recommendations:

1. In a patient considered for NIVL treatment, an invasive diagnosis with the complementary use of venography and IVUS is recommended.
2. Dynamic IVUS evaluation of NIVL is recommended; this includes breath hold and maneuvers that increase intra-abdominal pressure. Fixed lesions are more likely to be pathological, whereas dynamic compressions vary with such maneuvers and are less likely to be pathological.
3. Using thresholds of >50% area reduction or >61% diameter stenosis on IVUS at the NIVL is correlated with symptom improvement following venous stent placement. Intervention below the stated thresholds is not recommended.
4. The use of venography thresholds alone for the diagnosis and treatment of NIVL is less well established.
5. Axial imaging with CT or magnetic resonance imaging can help confirm the presence of anatomy that may be associated with a clinically significant NIVL. The final diagnosis and intention to treat, however, are based on clinical evaluation and venography/IVUS.

The use of IVUS for NIVL intervention has become commonplace, primarily for its greater sensitivity for venous pathology, particularly compression, over 2-dimensional/

multiplanar venography.<sup>5</sup> The limitations of venography are most notable in the anterior-posterior projection, where detection of lesions is limited on single-plane venography.<sup>25</sup> A study of 345 consecutive limbs with suspected NIVL demonstrated that venography underestimated the median degree of stenosis by 30% in comparison with IVUS. In this study, the sensitivity of venography in comparison with IVUS for detection of a stenosis >70% was only 45%.<sup>26</sup> Similarly, in the prospective VIDIO study (Venogram Versus IVUS for Diagnosing Iliac Vein Obstruction), IVUS identified 30% more stenotic lesions of 50% severity or greater compared with venography alone.<sup>27</sup> IVUS is also sensitive for detecting vessel wall features, including mural thickening, residual thrombus, synechia, trabeculation, and nonfunctional valves. Dynamic lesions, where the severity of stenosis may vary with factors that include hydration, respiratory phasicity, and variation in intra-abdominal pressure, may not warrant routine treatment, and caution should be applied before stent placement.<sup>28</sup> Further study is needed to determine the impact of identifying these features on intraprocedural decision-making.<sup>28</sup>

The definitive threshold for treatment to improve symptoms among patients with NIVL remains an area of ongoing debate and investigation. Historically, an area reduction of >50% at a NIVL has been applied as a metric for patient selection.<sup>5</sup> The VIDIO study demonstrated that among 48 patients with NIVL, an IVUS diameter reduction of >61% at the lesion was significantly predictive of clinical success; area as a metric was not found to be predictive (Figure 2).<sup>29</sup> An isolated measurement alone is often not sufficient to predict clinical improvement. In this cohort, among 68 patients undergoing venous intervention for advanced chronic venous disease, including both NIVL and postthrombotic etiologies, a preintervention cross-sectional area reduction of >54% by IVUS best predicted clinical improvement. Thus, further investigation is needed to determine optimal measurement methods and treatment thresholds. Furthermore, the effects of hydration and patient positioning need to be further studied. Fixed lesions are not affected by patients' breathing or position; however, we caution against establishing a diagnosis of NIVL in dynamic lesions.

CT venography has previously shown value in the detection of thrombus within abdominal/pelvic venous structures.<sup>30</sup> However, there are no large studies that specifically correlate anatomic features/metrics of NIVL on CT or magnetic resonance imaging with the presence of venous stasis symptoms. A retrospective series of 50 asymptomatic patients found that 24% had >50% diameter compression of the left iliac vein on CT.<sup>3</sup> MR venography demonstrated 90% sensitivity in a retrospective series of 28 patients with NIVL; however, its use is limited by its availability, patient tolerance, and potential for artifacts.<sup>31</sup> Venous duplex ultrasonography





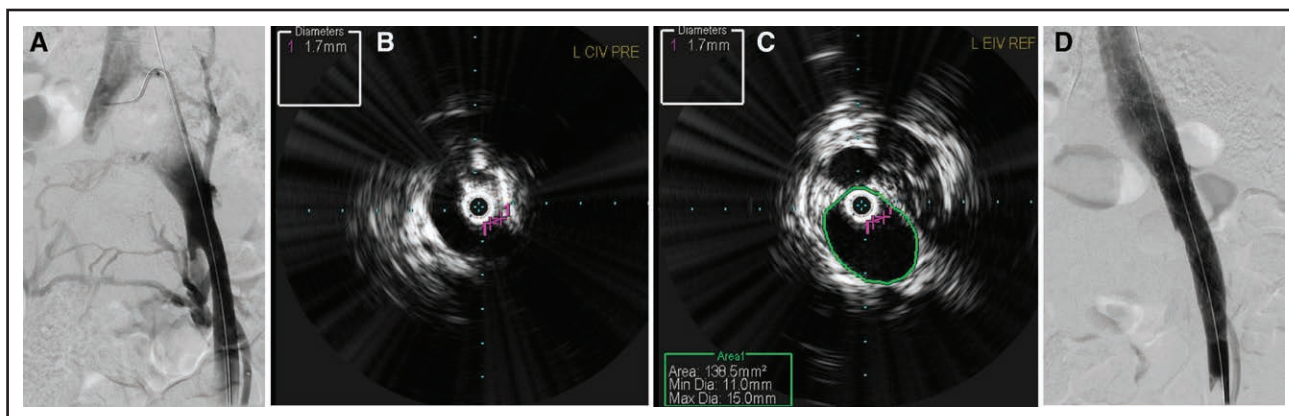

**Figure 2. Venographic and intravascular ultrasound (IVUS) images from a nonthrombotic iliac vein lesion (NIVL) treatment procedure.**

**A**, Digital subtraction left external iliac venography demonstrating left common iliac vein lesion with ascending lumbar and cross-pelvic collateral drainage; this patient has no prior history of deep vein thrombosis. **B**, IVUS image demonstrating a left common iliac vein compression lesion caused by the right common iliac artery and underlying vertebral body; purple cursors on the image reflect the minimum diameter at the lesion. **C**, IVUS image demonstrating lumen measurement at the selected reference vessel (left external iliac vein). This demonstrates a >61% diameter stenosis (average of the reference relative to the minimum diameter at the compression lesion relative to the minimum diameter measured in part **B**). Given the average diameter of 13 mm at the reference vessel, a 14 mm diameter stent size was selected. **D**, Digital subtraction left external iliac venography following placement of a 14×120 mm self-expanding venous stent.

may be an alternative method to diagnose NIVL noninvasively in centers with local expertise in this modality. While not predictive of symptoms, these data suggest that anatomic features of NIVL can be identified by axial imaging and may be of value in assessing for NIVL in the presence of symptoms.

## TECHNICAL CONSIDERATIONS FOR NIVL STENT PLACEMENT

Consensus recommendations:

1. The choice of stent size and length in NIVL should depend on IVUS for diameter/length measurements with complementary fluoroscopy for length measurements.
2. Stent migration in NIVL can have devastating consequences. Measures to mitigate the possibility of stent migration and complications, including appropriate device diameter and length, are mandatory.
3. Although the approach to selecting stent diameter in NIVL is variable, sizing based on the normal reference vessel (eg, the external iliac vein) is generally recommended. In the presence of a significant compression, prestenotic dilation may be present and should not be used for sizing.
4. Stents for NIVL should be extended into the straight portion of the external iliac vein to limit stent migration and other complications.

Stent sizing differs based on design. Nitinol stents are more likely to reach their rated diameter compared with elgiloy stents. The final diameter of elgiloy stents is a function of the deployed length and adequate fixation at the ends of the stent. Length determinations can be

aided with the use of marker catheters or markings on IVUS catheters during fluoroscopy. Measurement of vessel diameters is most accurate utilizing IVUS, as previously noted.

A literature review of 31 studies examining 54 instances of venous stent migration demonstrated a significant number of cardiopulmonary stent migrations.<sup>32</sup> Migration of stents to the heart occurred in 56% (n=30), and 24% (n=13) migrated to the pulmonary artery. The overall mortality rate in this cohort was 16.2% (n=6/37 with available mortality data). Notably, among the migrating stents with reported sizing information, 82.6% (n=38/46) were shorter than 60 mm, and none were longer than 100 mm. Furthermore, 44 of 47 migrating stents measured 14 mm or smaller in diameter. In a parallel observation of the Manufacturer and User Facility Device Experience database, the majority of reported migrating venous stents, spanning various manufacturers, were implanted for NIVL.<sup>33</sup>

Guidelines for stent sizing in investigational device exemption trials ranged from 1 to 4 mm oversizing compared with the normal reference vessel segment chosen. For example, in both the ABRE (Medtronic, Minneapolis, MN) and VIRTUS (Boston Scientific, Maple Grove, MN) clinical trials, stent sizing was established based on an operator-defined 2-mm oversizing compared with the normal reference vessel segment chosen.<sup>14,34</sup> The Zilver Vena trial (Cook Medical, Bloomington, IN) recommended oversizing ranging from 1 to 4 mm in comparison with the normal reference vessel.<sup>35</sup> Consistent with other investigational device exemption studies, Venovo's (Becton Dickinson, Tempe, AZ) instructions for use also proposed a 1- to 3-mm oversizing concerning the selected normal reference vessel.<sup>36</sup>

Pre- and poststent placement dilation to match the reference vessel was also recommended in these trials. Given the variability in approaches for sizing, we recommend following the manufacturer's instructions for use.

Evidence from a meta-analysis indicates a higher propensity for stent migration among stents shorter than 60 mm.<sup>32</sup> Although previous studies linked longer stent length with an increased risk of in-stent re-thrombosis and stent occlusion,<sup>37</sup> these findings were likely reflective of postthrombotic disease, and this risk may not apply to NIVL. In a subset analysis of 41 patients with NIVL from a recent investigation, patency was 98% at 6 months, independent of stent length.<sup>38</sup>

## OPTIMAL MEDICAL THERAPY AND SURVEILLANCE FOR PATIENTS WITH NIVL

Consensus recommendations:

1. The routine use of anticoagulation or antiplatelet therapy for untreated NIVL is not supported.
2. In treated patients with NIVL with no evidence of previous venous thromboembolism (either by imaging or history), there is no consensus that anticoagulation or antiplatelet therapy is necessary.
3. An assessment of thrombotic risk in patients with NIVL should be made. If anticoagulation or antiplatelet therapy is indicated, the agent, dose, and duration should be tailored accordingly.
4. Routine early and long-term clinical surveillance, including imaging of patients with NIVL following stent placement, should be performed. Imaging to assess the stent is per practitioner preference (eg, ultrasound or axial imaging). Attention should be paid to stent-related adverse events such as migration and stenosis/thrombosis.

The incidence of iliac vein compression in an asymptomatic population has been estimated between 25% and 66%. One series reported that nearly 25% of asymptomatic patients evaluated for abdominal pain in the emergency department had >50% diameter compression and up to 66% had >25% diameter compression (correlating to 50% area stenosis); none had a history of prior deep vein thrombosis (DVT).<sup>3</sup> In 1 retrospective series of patients with acute iliofemoral DVT, 84% had evidence of iliac vein compression.<sup>39</sup> In another study, 65% of patients with a DVT and iliac compression had additional contributing risk factors for DVT development.<sup>4</sup> However, the presence of compression alone as a solitary risk factor has not been described; indeed, most patients with anatomic compression will never have a DVT. Thus, antithrombotic prophylaxis for anatomic compression alone is not currently warranted.

High patency rates have been achieved using a variety of antithrombotic approaches, including no anticoagulation, no antiplatelet, low-dose oral anticoagulants, and short-duration low molecular weight heparin. A 2018

Delphi consensus statement recommended anticoagulation during the first 6 to 12 months (low molecular weight heparin for the first 2–6 weeks and a direct oral anticoagulant thereafter) as the preferred treatment and concluded that there was no consensus for antiplatelet therapy.<sup>40</sup> More recent studies have concluded that anticoagulation and antiplatelet therapy are not needed in patients with NIVL, with cohort studies and editorials supporting this approach.<sup>41,42</sup> Therefore, it may be reasonable to limit or discontinue antithrombotic therapy following treatment for NIVL.

If stent-bearing patients with NIVL have other factors that increase thrombotic risk, these factors take precedence over the presence of a stent for NIVL.<sup>43</sup> Thrombotic risk factors may include inherited thrombotic disorders, active cancer, and chronic inflammatory conditions.

Appropriate patient selection and proper stent placement technique are integral to preventing potentially life-threatening events, such as stent migration.<sup>32,44</sup> Nonetheless, well-placed stents can have complications and failures in the short or long term. Imaging surveillance assesses these events and should be a part of ongoing clinical follow-up. The long-term patency of stents placed for NIVL ranges from 96% to 99%, as observed in multicenter cohorts.<sup>14,34,45</sup> While some studies suggest that extended long-term surveillance for patients with NIVL may not be necessary,<sup>46</sup> the lack of long-term data on the performance of dedicated venous stents argues for continued clinical and imaging surveillance.

## FUTURE DIRECTIONS IN RESEARCH AND EDUCATION

Consensus recommendations:

1. Evidence-based appropriateness of treatment and longitudinal management of patients with NIVL should be supported by long-term prospective trials, to include the following:
  - a. Outcomes focusing on patient QOL measures
  - b. Appropriateness emphasizes patient selection, intervention technique, and postprocedure optimal medical therapy and surveillance.
2. Future directions in NIVL research include the establishment of consensus guidelines with multi-societal endorsement.
3. Directions in NIVL education include the dissemination of future appropriateness guidelines to providers treating NIVL and to referring practitioners as the standard of care through societal endorsement.
  - a. A comprehensive evaluation of patients with NIVL includes expertise in other etiologies possibly contributing to patient symptoms. With limited venous exposure in current training paradigms, additional postgraduate training may be necessary.

- b. In addition to societal endorsement, physicians should adhere to the standard of care and appropriate guidelines. Physicians must participate in tracking and reporting their quality outcomes.

The challenge of developing consensus documents for the treatment and management of patients with NIVL stems from the paucity of rigorous data supporting a specific treatment strategy.

Studies need to focus on defining who benefits the most from the treatment of NIVL and defining the determinants of treatment success. Some retrospective data suggest that endovascular therapy of NIVL is associated with benefits. However, other studies suggest that some patients show no improvement or show clinical deterioration following stent placement.<sup>47</sup> There is a dearth of research comparing medical therapy to endovascular intervention.<sup>48–52</sup> Determinants of success should include not only technical outcomes but also QOL measures. The focus on patient-centric outcomes is essential, but no consensus exists on which QOL instrument most accurately reflects the clinical benefit of NIVL treatment.<sup>53</sup> The choice of postintervention anticoagulation may not be associated with rates of restenosis, and the optimal regimen may need to be tailored to the patient.<sup>43,54</sup> Similarly, surveillance protocols need to be defined by exploring thresholds that contribute to restenosis and the need for intervention.

Specific research questions, such as intervention thresholds, optimal postoperative pharmacological strategies, and recommended surveillance intervals, will inform future guidelines documents. Additionally, the impact of NIVL on at-risk populations and underrepresented minority populations needs further study to optimize clinical outcomes. Ultimately, multi-specialty endorsement is essential for not only the dissemination of these recommendations but also the widespread acceptance required to mitigate the inconsistent management of patients with NIVL.

A comprehensive evaluation of patients with NIVL includes expertise not only in venous education but also in other etiologies possibly contributing to patient symptoms. With limited venous exposure in current training paradigms,<sup>55,56</sup> additional education for individuals treating NIVLs may be necessary. Physicians should adhere to evidence-based guidelines to ensure adherence to the standard of care. Furthermore, appropriateness of care requires accountability, starting with physicians tracking their quality outcomes.<sup>57</sup>

## ARTICLE INFORMATION

Received March 6, 2024; accepted June 19, 2024.

### Affiliations

Division of Interventional Radiology, Department of Radiology, Northwestern University Feinberg School of Medicine, Chicago, IL (K.R.D.). Division of Vascular and Interventional Radiology, Department of Radiology, MedStar Georgetown

University Hospital, Washington, DC (S.S.S.). Center for Vein Disease, Division of Vascular Surgery, Englewood Hospital and Medical Center, NJ (S.E.). Vascular Care Connecticut, Darien, CT (P.J.G.). EndoVascular Consultants, Wilmington, DE (M.J.G.). Lake Washington Vascular Surgeons, Bellevue, WA (K.G.). Department of Vascular Surgery, MedStar Washington Hospital Center, DC (M.M.K.). Bradenton Cardiology Center, Manatee Memorial Hospital, Bradenton, FL (S.J.M.). Venous and Lymphatic Center, Sanger Heart and Vascular, Atrium Health, Charlotte, NC (E.H.M.). Division of Cardiology, Beth Israel Deaconess Medical Center, Boston, MA (E.A.S.). Division of Vascular and Endovascular Surgery, Mount Sinai Health System, New York, NY (W.T.). Department of Vascular Medicine, OhioHealth Riverside Methodist Hospital, Columbus, OH (R.K.).

### Acknowledgments

The authors thank the members of the American Venous Forum and the American Vein and Lymphatic Society who participated in the roundtable discussion to develop these consensus statements and Laurie LaRusso, MS, ELS (Chestnut Medical Communications) for medical editing paid for by the VIVA Foundation.

### Sources of Funding

The VIVA Foundation funded this work.

### Disclosures

Dr Desai reports consulting: W.L. Gore, Shockwave Medical, Asahi Intecc, Veryan, Cordis, Surmodics, CSI, Cook Medical, Boston Scientific, Becton Dickinson/CR Bard, Medtronic, Penumbra, Tactile Medical, and Philips; and speakers' bureau: Cook Medical, Boston Scientific, Becton Dickinson/CR Bard, Medtronic, Penumbra, Tactile Medical, and Philips. Dr Elias reports consulting: AngioDynamics, Becton Dickinson (BD), Boston Scientific, Cook Medical, Crossfire Medical, Elastimed, Medtronic, Philips, Sun Scientific, Theraclion, USA Therm, VVT Medical, and VB Devices; and stock/ownership: USA Therm, VVT Medical, VB Devices, and Envivo (stock options). Dr Gagne reports consulting: Cook Medical, Phillips, Medtronic, and Boston Scientific; speakers' bureau: Cook Medical and Medtronic; and research support: Philips. Dr Garcia reports consulting: Philips & Vesper Medical; and stock/ownership: Vesper Medical. Dr Gibson reports consulting: Boston Scientific, Gore, Medtronic, Philips, and Koya; speakers' bureau: Janssen; and research support: Medtronic, Gore, and Boston Scientific. Dr Kiguchi reports speakers' bureau: Medtronic and Boston Scientific. Dr Kolluri reports consulting: Abbott, Auxetics, Diachii Sankyo, Koya Medical, Medtronic, NAMS, Penumbra, Philips, Surmodics, USA Therm, and VB Devices. Dr Mathews reports consulting: Philips, Boston Scientific, Innova Vascular, Akura, Contego, Reflow Medical, Medtronic, Bolt, Shockwave, Fastwave, Inera, Inquis, and Endologix; speakers' bureau: Philips, Boston Scientific, Penumbra, Cordis, Cardiva, Reflow Medical, and Shockwave; stock/ownership: Contego, Akura, Innova Vascular, Protexa, and Reflow Medical; and research support: Boston Scientific, Penumbra, Contego, Philips, Reflow Medical, Tirreme, Abbott, and Recor. Dr Murphy reports consulting: BD/Bard, Boston Scientific, Cook, Cordis, Gore, Medtronic, and Philips; speakers' bureau: BD/Bard, Boston Scientific, Cook, Medtronic, and Philips; and research support: BD/Bard, Gore, Medtronic, and Mercator. Dr Sabri reports consulting: Boston Scientific, Medtronic, and Retriever Medical; research support: Inquis Medical; and data safety monitoring board: Alucent Medical. Dr Secemsky reports consulting: Abbott, BD, Boston Scientific, Bristol Myers Squibb, Cagent, Conavi, Cook, Cordis, Gore, InfraRedx, Medtronic, Philips, Recor, Shockwave, Siemens, and Terumo and VentureMed; speakers' bureau: Abbott, BD, Boston Scientific, BMS, Cagent, Conavi, Cook, Cordis, Gore, InfraRedx, Medtronic, Philips, Recor, Shockwave, Siemens, and Terumo and VentureMed; research support: National Institutes of Health/National Heart, Lung, and Blood Institute K23HL150290, and Food & Drug Administration, Society for Cardiovascular Angiography and Interventions; grants to institution: Abbott, BD, Boston Scientific, Cook, Medtronic, and Philips. Dr Ting reports consulting: Boston Scientific and research support: Boston Scientific.

## REFERENCES

- Mahnken AH, Thomson K, de Haan M, O'Sullivan GJ. CIRSE standards of practice guidelines on ilioacaval stenting. *Cardiovasc Intervent Radiol*. 2014;37:889–897. doi: 10.1007/s00270-014-0875-4
- Raju S. Best management options for chronic iliac vein stenosis and occlusion. *J Vasc Surg*. 2013;57:1163–1169. doi: 10.1016/j.jvs.2012.11.084
- Kibbe MR, Ujiki M, Goodwin AL, Eskandari M, Yao J, Matsumura J. Iliac vein compression in an asymptomatic patient population. *J Vasc Surg*. 2004;39:937–943. doi: 10.1016/j.jvs.2003.12.032
- Oguzkurt L, Ozkan U, Ulsan S, Koc Z, Tercan F. Compression of the left common iliac vein in asymptomatic subjects and patients with left iliofemoral



- deep vein thrombosis. *J Vasc Interv Radiol.* 2008;19:366–70; quiz 371. doi: 10.1016/j.jvir.2007.09.007
5. Raju S, Neglen P. High prevalence of nonthrombotic iliac vein lesions in chronic venous disease: a permissive role in pathogenicity. *J Vasc Surg.* 2006;44:136–43; discussion 144. doi: 10.1016/j.jvs.2006.02.065
  6. Marston W, Fish D, Unger J, Keagy B. Incidence of and risk factors for ilio-caval venous obstruction in patients with active or healed venous leg ulcers. *J Vasc Surg.* 2011;53:1303–1308. doi: 10.1016/j.jvs.2010.10.120
  7. Raju S, Kirk OK, Jones TL. Endovenous management of venous leg ulcers. *J Vasc Surg Venous Lymphat Disord.* 2013;1:165–172. doi: 10.1016/j.jvs.2012.09.006
  8. Joh M, Desai KR. Treatment of nonthrombotic iliac vein lesions. *Semin Intervent Radiol.* 2021;38:155–159. doi: 10.1055/s-0041-1727101
  9. Secemsky EA, Parikh SA, Kohi M, Lichtenberg M, Meissner M, Varcoe R, Holden A, Jaff M, Chalyan D, Clair D, et al. Intravascular ultrasound guidance for lower extremity arterial and venous interventions. *EuroIntervention.* 2022;18:598–608. doi: 10.4244/EIJ-D-21-00898
  10. Rizvi SA, Ascher E, Hingorani A, Marks N. Stent patency in patients with advanced chronic venous disease and nonthrombotic iliac vein lesions. *J Vasc Surg Venous Lymphat Disord.* 2018;6:457–463. doi: 10.1016/j.jvs.2018.02.004
  11. Dey S, Guthmiller KB, Varacallo M. Complex regional pain syndrome. In: StatPearls. StatPearls Publishing; 2024.
  12. Koirala A, Pourafshar N, Daneshmand A, Wilcox CS, Mannemuddhu SS, Arora N. Etiology and management of edema: a review. *Adv Kidney Dis Health.* 2023;30:110–123. doi: 10.1053/j.akdh.2022.12.002
  13. Kolluri R, Bashir R, Matros T, Albers A, Fowler BC, Frederick A, Gupta A, Patil N, Davis P, Ansel G. Prevalence and predictors of elevated central venous pressure and obstructive sleep apnea in patients with lower extremity chronic venous disease. *J Vasc Surg Venous Lymphat Disord.* 2020;8:775–782. doi: 10.1016/j.jvs.2019.12.071
  14. Murphy E, Gibson K, Sapoval M, Dexter DJ, Kolluri R, Razavi M, Black S. Pivotal study evaluating the safety and effectiveness of the Abre venous self-expanding stent system in patients with symptomatic iliofemoral venous outflow obstruction. *Circ Cardiovasc Interv.* 2022;15:e010960. doi: 10.1161/CIRCINTERVENTIONS.121.010960
  15. Rognoni C, Lugli M, Maletti O, Tarricone R. Venous stenting for patients with outflow obstruction and leg ulcers: cost-effectiveness and budget impact analyses. *J Comp Eff Res.* 2020;9:705–720. doi: 10.2217/ce-2020-0030
  16. Kiernan TJ, Yan BP, Cubeddu RJ, Rengifo-Moreno P, Gupta V, Inglessis I, Ning M, Demirjian ZN, Jaff MR, Buonanno FS, et al. May-Thurner syndrome in patients with cryptogenic stroke and patent-foramen ovale: an important clinical association. *Stroke.* 2009;40:1502–1504. doi: 10.1161/STROKEAHA.108.527366
  17. Lamvu G, Carrillo J, Ouyang C, Rapkin A. Chronic pelvic pain in women: a review. *JAMA.* 2021;325:2381–2391. doi: 10.1001/jama.2021.2631
  18. Soysal ME, Soysal S, Vicdan K, Ozer S. A randomized controlled trial of goserelin and medroxyprogesterone acetate in the treatment of pelvic congestion. *Hum Reprod.* 2001;16:931–939. doi: 10.1093/humrep/16.5.931
  19. Meissner MH, Khilnani NM, Labropoulos N, Gasparis AP, Gibson K, Greiner M, Learman LA, Atashroo D, Lurie F, Passman MA, et al. The Symptoms-Varices-Pathophysiology classification of pelvic venous disorders: a report of the American Vein & Lymphatic Society International Working Group on Pelvic Venous Disorders. *J Vasc Surg Venous Lymphat Disord.* 2021;9:568–584. doi: 10.1016/j.jvs.2020.12.084
  20. O'Brien MT, Gillespie DL. Diagnosis and treatment of the pelvic congestion syndrome. *J Vasc Surg Venous Lymphat Disord.* 2015;3:96–106. doi: 10.1016/j.jvs.2014.05.007
  21. Daugherty SF. Nonthrombotic venous obstructions cause pelvic congestion syndrome. *J Vasc Surg Venous Lymphat Disord.* 2015;3:117–118. doi: 10.1016/j.jvs.2014.10.008
  22. Larkin TA, Hovav O, Dwight K, Villalba L. Common iliac vein obstruction in a symptomatic population is associated with previous deep venous thrombosis, and with chronic pelvic pain in females. *J Vasc Surg Venous Lymphat Disord.* 2020;8:961–969. doi: 10.1016/j.jvs.2020.02.011
  23. Santoshi RKN, Lakhanpal S, Satwah V, Lakhanpal G, Malone M, Pappas PJ. Iliac vein stenosis is an underdiagnosed cause of pelvic venous insufficiency. *J Vasc Surg Venous Lymphat Disord.* 2018;6:202–211. doi: 10.1016/j.jvs.2017.09.007
  24. Gavrillov SG, Vasilyev AV, Krasavin GV, Moskalenko YP, Mishakina NY. Endovascular interventions in the treatment of pelvic congestion syndrome caused by May-Thurner syndrome. *J Vasc Surg Venous Lymphat Disord.* 2020;8:1049–1057. doi: 10.1016/j.jvs.2020.02.012
  25. Lau I, Png CYM, Eswarappa M, Miller M, Kumar S, Tadros R, Vouyouka A, Marin M, Faries P, Ting W. Defining the utility of anteroposterior venography in the diagnosis of venous iliofemoral obstruction. *J Vasc Surg Venous Lymphat Disord.* 2019;7:514–521.e4. doi: 10.1016/j.jvs.2018.11.012
  26. Neglen P, Raju S. Intravascular ultrasound scan evaluation of the obstructed vein. *J Vasc Surg.* 2002;35:694–700. doi: 10.1067/mva.2002.121127
  27. Gagne PJ, Tahara RW, Fastabend CP, Dzieciuchowicz L, Marston W, Vedantham S, Ting W, lafrati MD. Venography versus intravascular ultrasound for diagnosing and treating iliofemoral vein obstruction. *J Vasc Surg Venous Lymphat Disord.* 2017;5:678–687. doi: 10.1016/j.jvs.2017.04.007
  28. Laborda A, Sierre S, Malve M, De Blas I, Ioakeim I, Kuo WT, De Gregorio MA. Influence of breathing movements and Valsalva maneuver on vena caval dynamics. *World J Radiol.* 2014;6:833–839. doi: 10.4329/wjr.v6.i10.833
  29. Gagne PJ, Gasparis A, Black S, Thorpe P, Passman M, Vedantham S, Marston W, lafrati M. Analysis of threshold stenosis by multiplanar venogram and intravascular ultrasound examination for predicting clinical improvement after iliofemoral vein stenting in the VIDIO trial. *J Vasc Surg Venous Lymphat Disord.* 2018;6:48–56.e1. doi: 10.1016/j.jvs.2017.07.009
  30. Thomas SM, Goodacre SW, Sampson FC, van Beek EJ. Diagnostic value of CT for deep vein thrombosis: results of a systematic review and meta-analysis. *Clin Radiol.* 2008;63:299–304. doi: 10.1016/j.crad.2007.09.010
  31. Muller M, Wolf F, Loewe C, Beitzke D, Zehetmayer S, Gschwandtner ME, Willfort-Ehringer A, Koppensteiner R, Schlager O. Preprocedural imaging modalities in patients undergoing ilio-caval venous recanalization and stent placement. *Vasc Med.* 2023;28:315–323. doi: 10.1177/1358863X231161938
  32. Sayed MH, Salem M, Desai KR, O'Sullivan GJ, Black SA. A review of the incidence, outcome, and management of venous stent migration. *J Vasc Surg Venous Lymphat Disord.* 2022;10:482–490. doi: 10.1016/j.jvs.2021.07.015
  33. United States Food and Drug Administration. MAUDE - manufacturer and user facility device experience database. Accessed November 13, 2023. <https://www.accessdata.fda.gov/scripts/cdrh/cfdocs/cfMAUDE/results.cfm>
  34. Razavi MK, Black S, Gagne P, Chiacchierini R, Nicolini P, Marston W; VIRTUS Investigators. Pivotal study of endovenous stent placement for symptomatic iliofemoral venous obstruction. *Circ Cardiovasc Interv.* 2019;12:e008268. doi: 10.1161/CIRCINTERVENTIONS.119.008268
  35. *Zilver Vascular Stent, Instructions for Use.* Cook Ireland Ltd; 2006. Accessed November 13, 2023. [https://www.accessdata.fda.gov/cdrh\\_docs/pdf5/P050017c.pdf](https://www.accessdata.fda.gov/cdrh_docs/pdf5/P050017c.pdf)
  36. *VenoVo Venous Stent System, Instructions for Use.* Bard Peripheral Vascular, Inc.; 2018. Accessed November 13, 2023. [https://www.accessdata.fda.gov/cdrh\\_docs/pdf18/P180037d.pdf](https://www.accessdata.fda.gov/cdrh_docs/pdf18/P180037d.pdf)
  37. Neglen P, Hollis KC, Olivier J, Raju S. Stenting of the venous outflow in chronic venous disease: long-term stent-related outcome, clinical, and hemodynamic result. *J Vasc Surg.* 2007;46:979–990. doi: 10.1016/j.jvs.2007.06.046
  38. Robertson B, Shapiro J, Muck A, Fellner AN, Recht M, Kulwicki A, Broering M, Kuhn B, Muck P. Venous stent patency is independent of total stented length in nonthrombotic iliac vein and post-thrombotic venous stenoses. *J Vasc Surg Venous Lymphat Disord.* 2023;11:339–345. doi: 10.1016/j.jvs.2022.07.006
  39. Chung JW, Yoon CJ, Jung SI, Kim HC, Lee W, Kim YI, Jae HJ, Park JH. Acute iliofemoral deep vein thrombosis: evaluation of underlying anatomic abnormalities by spiral CT venography. *J Vasc Interv Radiol.* 2004;15:249–256. doi: 10.1097/01.rvi.0000109402.52762.8d
  40. Milinis K, Thapar A, Shalhoub J, Davies AH. Antithrombotic therapy following venous stenting: international Delphi consensus. *Eur J Vasc Endovasc Surg.* 2018;55:537–544. doi: 10.1016/j.ejvs.2018.01.007
  41. Pappas PJ, Lakhanpal G, Lakhanpal S, Sulakvelidze L, Tran M, Shetty A, Kennedy R. Immediate postprocedure anticoagulation with factor Xa inhibitors of venous stents for nonthrombotic venous lesions does not increase stent patency. *J Vasc Surg Venous Lymphat Disord.* 2022;10:633–639.e1. doi: 10.1016/j.jvs.2021.10.014
  42. Xiao N, Desai KR. Antithrombotic therapy after venous stent placement. *Vasc Endovasc Rev.* 2020;3:e10. doi: 10.15420/ver.2020.06
  43. Kishore S, Khaja MS, Thornburg B, Sharma AM, Knuttinen MG, Shamoun F, Mantha S, Desai KR, Sista AK, Black SA, et al. Antithrombotic therapy after venous interventions: AJR expert panel narrative review. *AJR Am J Roentgenol.* 2022;219:175–187. doi: 10.2214/AJR.22.27413
  44. Badesha AS, Siddiqui MM, Bains BRS, Bains PRS, Khan T. A systematic review on the incidence of stent migration in the treatment of acute and chronic iliofemoral disease using dedicated venous stents. *Ann Vasc Surg.* 2022;83:328–348. doi: 10.1016/j.avsg.2021.12.084
  45. Dake MD, O'Sullivan G, Shammis NW, Lichtenberg M, Mwapatayi BP, Settlage RA; VERNACULAR Trial Investigators. Three-year results from the Venovo venous stent study for the treatment of iliac and femoral



- vein obstruction. *Cardiovasc Intervent Radiol*. 2021;44:1918–1929. doi: 10.1007/s00270-021-02975-2
46. Abdul-Haqq R, Novak Z, Pearce BJ, Matthews TC, Patterson MA, Jordan WD Jr, Passman MA. Routine extended follow-up surveillance of iliac vein stents for ilio caval venous obstruction may not be warranted. *J Vasc Surg Venous Lymphat Disord*. 2017;5:500–505. doi: 10.1016/j.jvsv.2017.01.018
  47. van Vuuren T, de Wolf MAF, Arnoldussen C, Kurstjens RLM, van Laanen JHH, Jalaie H, de Graaf R, Wittens CHA. Editor's Choice - Reconstruction of the femoro-ilio-caval outflow by percutaneous and hybrid interventions in symptomatic deep venous obstruction. *Eur J Vasc Endovasc Surg*. 2017;54:495–503. doi: 10.1016/j.ejvs.2017.06.023
  48. Bashar K, Shalan A, Sharafat Ali S, Tang T, Tiwari A. Endovascular versus medical treatment of venous compression syndrome of the iliac vein - a systematic review. *Vasa*. 2021;50:22–29. doi: 10.1024/0301-1526/a000911
  49. Hong L, Wang X, Fang Z, Sun X, Ge X, Chen C, Feng H, Hu H. Editor's Choice - Clinical efficacy of Venastent - a novel iliac vein stent for non-thrombotic iliac vein lesions: a multi-centre randomised controlled trial. *Eur J Vasc Endovasc Surg*. 2022;63:883–889. doi: 10.1016/j.ejvs.2022.04.005
  50. Rossi FH, Kambara AM, Izukawa NM, Metzger PB, Betelli CB, Almeida BL, Rodrigues TO, Masciarelli IP, Sousa AG, Rossi CB. Randomized double-blinded study comparing clinical versus endovascular treatment of iliac vein obstruction. *J Vasc Surg Venous Lymphat Disord*. 2015;3:117. doi: 10.1016/j.jvsv.2014.10.006
  51. Ye K, Lu X, Li W, Huang Y, Huang X, Lu M, Jiang M. Long-term outcomes of stent placement for symptomatic nonthrombotic iliac vein compression lesions in chronic venous disease. *J Vasc Interv Radiol*. 2012;23:497–502. doi: 10.1016/j.jvir.2011.12.021
  52. Rossi FH, Kambara AM, Izukawa NM, Rodrigues TO, Rossi CB, Sousa AG, Metzger PB, Thorpe PE. Randomized double-blinded study comparing medical treatment versus iliac vein stenting in chronic venous disease. *J Vasc Surg Venous Lymphat Disord*. 2018;6:183–191. doi: 10.1016/j.jvsv.2017.11.003
  53. Wu Z, Ma Y. A narrative review of the quality of life scales specific for chronic venous diseases. *Medicine (Baltim)*. 2021;100:e25921. doi: 10.1097/MD.00000000000025921
  54. Tran MA, Lakhanpal P, Lakhanpal S, Satwah VK, Lakhanpal G, Pappas PJ. Type of anti-thrombotic therapy for venous stenting in patients with non-thrombotic iliac vein lesions does not influence the development of in-stent restenosis. *Phlebology*. 2020;35:805–813. doi: 10.1177/0268355520941385
  55. Hicks CW, Kernodle A, Abularrage CJ, Heller JA. A national resident survey about the current state of venous education in vascular surgery training programs. *J Vasc Surg Venous Lymphat Disord*. 2017;5:897–904.e2. doi: 10.1016/j.jvsv.2017.06.014
  56. Siah MC, Abramowitz SD, Haser P, Ricotta J, Woo EY, Macsata R. Evaluating the venous experience in vascular surgery training. *J Vasc Surg Venous Lymphat Disord*. 2017;5:446–452. doi: 10.1016/j.jvsv.2017.01.015
  57. Gabel J, O'Dell T, Masuda E, Bianchi C, Kiang S, Abou-Zamzam A, Teruya TH. Who is treating venous disease in America today? *J Vasc Surg Venous Lymphat Disord*. 2019;7:610–614. doi: 10.1016/j.jvsv.2019.03.009



# Circulation: Cardiovascular Interventions